

# ARTICLE OPEN

Check for updates

# Outcome of intravitreal Avastin<sup>®</sup> injections in patients with macular oedema in Uganda: a cohort study

Rachel R. Kabunga<sup>1 ⊠</sup>, John Onyango<sup>1</sup>, Sam Ruvuma<sup>1</sup> and Simon Arunga<sup>1,2</sup>

© The Author(s) 2022, corrected publication 2022

**BACKGROUND:** To determine the outcome of Intravitreal Avastin (IVA) injections in patients with Macular Oedema (MO) in Uganda. **METHODS:** We prospectively recruited patients presenting with MO at the Department of Ophthalmology of Mbarara University of Science and Technology in Southern Uganda from November 2018 to April 2019. We treated them with intravitreal injection of Bevacizumab (Avastin®) and followed them up for three consecutive months after the initial injection. We collected information on baseline clinical presentation and 3 month outcomes. We performed a Student's t-test to compare central macular thickness (CMT) and best corrected visual acuity (BCVA) at baseline and at 3 months after IVA injections. We performed linear regression to test for predictors of change in CMT and BCVA at 3 months.

**RESULTS:** We enroled 32 patients (35 eyes) of which 29 patients (32 eyes) completed the follow up. The mean age was  $62.8 \pm 11.8$  years, and 53% were male. At 3 months after IVA, the mean CMT improved significantly from  $426.90 \pm 135.9 \,\mu$ m at baseline to  $311.20 \pm 134.80 \,\mu$ m (p = 0.0008). The mean BCVA improved from  $0.70 \pm 0.38$  at baseline to  $0.38 \pm 0.36 \,\log$ MAR units (p = 0.003). The improvement in CMT and BCVA were more marked in patients who had Diabetic ME compared to other causes. A high baseline CMT was a strong predictor of improvement in CMT at 3 months after IVA therapy. A worse baseline visual acuity was a predictor of improvement in vision at 3 months after IVA.

**CONCLUSIONS:** IVA therapy results in anatomical and visual improvement at 3 months especially in patients with Diabetic MO. Having a high baseline CMT was a predictor of good CMT outcome at 3 months while a worse vision at baseline was a predictor of better visual outcome at 3 months.

*Eye* (2022) 36:45–50; https://doi.org/10.1038/s41433-022-02006-5

# INTRODUCTION

Macular Oedema (MO) is an abnormal thickening of the macula due to the accumulation of excess fluid in the extracellular space of the retina [1]. MO occurs as a result of abnormal retinal vascular permeability and break down of the blood-retinal barrier mainly mediated by vascular endothelial growth factors (VEGF) and other cytokines [2]. Weakened and blocked retinal vessels allow extravasation and accumulation of fluid within the retinal tissue at the macular area. It results in retinal hypoxia with overexpression of VEGF, which in turn, will increase vascular permeability and enhance MO [1–3].

MO is caused by a variety of ophthalmic conditions such as diabetic retinopathy (DR), retinal vein occlusion (RVO), intraocular inflammation (uveitis), and pseudophakia [1]. Diabetic macular oedema (DMO) is the commonest type of MO. Globally, the prevalence of DMO is estimated at 7.48%. In Africa, it has been reported to be 3.2% in South Africa and 4.1% in Kenya [4]. These estimates are expected to rise further with the increasing prevalence of diabetes mellitus (DM) and the increased life expectancy of DM patients [4].

MO may be treated with intravitreal injection of anti-VEGF drugs. Bevacizumab (Avastin<sup>®</sup>; Genentech, South San Francisco,

California) is a recombinant humanised monoclonal IgG1 antibody that binds to and inhibits the biologic activity of human VEGF. It is an anti-VEGF drug approved by the Food and Drug Administration for the treatment of metastatic colorectal, ovarian, and many other cancers [5]. Avastin is currently used as an off-label drug in intravitreal administration for the treatment of wet age-related macular degeneration (ARMD), DMO, and cystoid macular oedema (CMO). CMO is a variant of MO which is most commonly caused by inflammatory processes within the eye that cause multiple cystlike (cystoid) areas of fluid to appear in the macula and cause oedema. Several studies have reported the effectiveness of Avastin in the treatment of MO caused by retinal vascular disorders as well as ARMD [3, 6]. Avastin is widely used because it is widely available, relatively cheap and comparable to other approved anti-VEGF drugs (Ranibizumab and Aflibercept) [7].

In Uganda, a modest proportion of patients with MO are treated with IVA. However, the response to this treatment in a predominantly black population has not been systematically presented. The purpose of this study was to determine the outcomes of IVA injections in patients with MO in Uganda, three months after treatment, and to investigate predictors of a good response.

<sup>&</sup>lt;sup>1</sup>Department of Ophthalmoogy, Mbarara University of Science and Technology, Mbarara, Uganda. <sup>2</sup>International Centre for Eye Health, London School of Hygiene & Tropical Medicine, London, UK. <sup>Se</sup>email: rachelkabunga@gmail.com

# 46

#### METHODS Ethics statement

#### Ethics statement

This study adhered to the tenets of the Helsinki declaration. Approval of the study was obtained from the institutional ethical committee (Ref: MUREC 1/7) and informed consent was obtained from all patients before enrolment.

#### Design

This was a prospective cohort study conducted at Mbarara University and Referral Hospital Eye Centre (MUHREC), Mbarara, South-Western Uganda. All patients presenting to MURHEC with MO from November 2018 to April 2019 were recruited.

# **Case definition**

MO was defined as a central macular thickness (CMT) of above 250  $\mu m$  or a perifoveal thickness of above 320  $\mu m$  as determined by Optical Coherence Tomography ([OCT] [cirrus HD-OCT 500, carl Zeiss, Germany]). All patients who had retinal changes were subjected to OCT screening for MO by any ophthalmologist in the clinic. Those who had MO were sent to the principal investigator for further examination and assessment of eligibility criteria.

### Inclusion

We included all individuals aged 18 and above with OCT evidence of MO.

#### Exclusion

We excluded all patients with other retinal visual impairing conditions such as glaucoma, optic atrophy, retinitis pigmentosa and macular dystrophies; all patients whose fundus assessment was impossible due to media opacity and those who had received laser therapy.

#### Variables

We collected data on demographics and also on past medical and ocular history. Random blood sugar was measured. All participants underwent full ocular examination including Best Corrected Visual Acuity (BCVA) using Snellen's chart and recorded as logMAR, intraocular pressure (IOP) measurement with Goldman applanation, slit lamp biomicroscopy and dilated fundoscopy using a 90D lens. The OCT testing using a spectral-domain OCT (Cirrus HD-OCT 500, Carl Zeiss, Germany) was perfomed thereafter. The cause of MO was determined clinically, after a dilated fundoscopy, by the principal investigator, and confirmed by a medical retina specialist. Participants were then treated with Avastin in the operating theatre. The main outcome measures were CMT and BCVA at 3 months after the IVA injections. Vision was classified as "Normal vision" >6/9, "mild visual impairment (VI)" 6/12-6/18, "moderate VI" 6/18-6/60, "severe VI" 6/60-3/60 and, "Blind" 3/60 [8].

#### **IVA procedure**

In the operating room, tetracaine 1% was instilled in the patient's eye. Then the eye was prepared with 5% povidone iodine irrigation in the fornices. An injection of 1.25 mg/0.05 mL of Avastin was given using a tuberculin syringe and 30-gauge needle at 3.5 to 4 mm posterior to the limbus. A prophylactic topical antibiotic (ciprofloxacin 0.3%, 1 drop qid) was given for five days after the IVA.

#### Follow up

All participants were reviewed monthly for three months. Full ocular examination including BCVA and OCT testing were repeated on each visit. On each monthly visit, additional IVA injection was given to those whose MO had not resolved.

#### Data analysis

Stata version 13.0 was used. Baseline characteristics were presented in mean (SD) or proportions in a table. The causes of MO were calculated as proportions. A Student's t-test was used to compare mean CMT and BCVA at the baseline with those of 3 months after IVA treatment. For purposes of analysis, an improvement in CMT was taken as the difference between CMT at 3 months (cmt3) versus baseline (cmt0), i.e. cmt0 - cmt3 to give a positive value if improved, zero if no change and a negative value if worsened. Improvement in vision was taken as the difference between

logMAR vision at 3 months (va3) versus baseline (va0), i.e. va0 - va3 to give a positive value if improved, zero if no change and a negative value if worsened. Univariable linear regression was used to analyse for baseline factors associated with a change in CMT and vision at 3 months. Factors with a crude *p* value of < 0.1 were included in the multivariable model and a back stepwise approach used to retain factors with *p* less than 0.05.

# RESULTS

During the study period, we enroled 32 patients (35 eyes). Three patients were lost to follow up, and 29 (32 eyes) completed the study. The baseline characteristics are given in Table 1. The mean age was  $62.8 \pm 11.8$  years, 53% were male. Most of our participants were either diabetic (24/32) or hypertensive (20/32) and 13/32 were hypertensive and diabetic. The mean baseline CMT was  $426.9 \pm 135.9 \,\mu\text{m}$  and BCVA was  $0.7 \pm 0.38 \,\log$ MAR. DR and RVO were the commonest causes of MO accounting for 53.1% and 25.0% respectively.

Overall, the mean CMT at 3 months decreased by 115.7 (±203.05)  $\mu$ m, (p = 0.0008). A total of 11/32 (34.4%) achieved a CMT of less than or equal to 250  $\mu$ m. Of these, one required 2

Table 1. Baseline Characteristics of the study participants, N = 32.Characteristicsn

Characteristics	n	%
Gender		
Male	17	53.41%
Female	15	46.9%
Education		
None & Primary	13	40.6%
Secondary	9	28.1%
Tertiary	10	31.3%
Comorbidity*		
Diabetes Mellitus only	11	34.4%
Hypertension only	7	21.9%
Hypertension & Diabetes	13	40.6%
Renal disease	3	9.4%
Hyperlipidemia	1	3.1%
Heart disease	1	3.1%
Baseline BCVA		
Mild VI ( < 6/9 to 6/18)	7	21.9%
Moderate VI (<6/18>6/60)	19	59.4%
Severe VI ( < 6/60)	6	18.7%
Pattern of MO		
Diffuse	12	37.6%
Cystoid	10	31.2%
Sub Retinal Fluid	10	31.2%
Clinical Cause		
Diabetic Retinopathy	17	53.1%
Hypertensive Retinopathy	4	12.5%
Post-Operative MO	3	9.4%
Retinal Vein Occlusion	8	25.0%
IVA treatment		
2 Injections	4	12.5%
3 Injections	28	87.5%

*BCVA* best corrected visual acuity, *LogMAR* logarithm of minimum angle of resolution, *CMT* central macular thickness, *OCT* optical coherence tomography, *ERM* epiretinal membrane, *VI* Visual impairment, *MO* macular oedema. \*The totals on comorbidity exceed 100% because some patients had more than one condition.

injections and ten required 3. There was an improvement in BCVA in 22/32 (68.7%) eyes from the baseline with a mean difference of 0.34(±0.60) logMAR units (p = 0.003). Of these, 16/22 (72.7%) had normal vision and 6/22 (27.3%) had moderate impairment. Evolution of CMT and BCVA is shown in Figs. 1 and 2.

Changes in CMT and BCVA across the different pathologies are presented in Table 2. A significant improvement in CMT was observed in patients with RVO while a significant improvement in BCVA was observed in patients with DR.

Table 3 shows predictors of a change in CMT after IVA. After adjusting for potential confounders, having a high CMT at baseline was associated with an improvement in CMT at 3 months (adjusted coefficient 0.86 [95% CI 0.48–1.24], p < 0.001).

Table 4 shows predictors of improvement in BCVA after IVA. After adjusting for confounders, having smoked and baseline

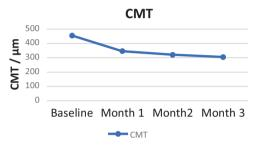

Fig. 1 Evolution of CMT during follow ups.

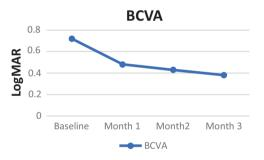



BCVA were the strongest predictors of improvement in vision at 3 months (adjusted coefficient 0.37 [95% CI 0.14–0.60], p = 0.003) and (adjusted coefficient 1.18 [95% CI 0.86–1.50], p < 0.001) respectively.

We examined the relationship between improvement in BCVA at 3 months and resolution of the CMT (Fig. 3). As CMT reduced, BCVA improved.

# DISCUSSION

MO is a sight-threatening condition that affects most commonly diabetic patients, and it is a leading cause of visual loss among working-age individuals globally [3, 9]. MO occurs in a wide variety of pathologic conditions and represents the final common phenotype of several pathophysiologic processes that involve the damage of retinal vessels and disruption of the inner BRB [1, 10]. In this study, we found that MO was commonly caused by DR (53.1%) and RVO (25.0%) as reported by many other studies [4, 11, 12].

Our study assessed the effect of IVA therapy for MO at three months. We found that overall, IVA therapy resulted in both anatomical and functional improvement at three months after treatment. Our study was different from most in that is considered all causes of MO compared to other studies that focused on outcomes of IVA in either DMO or RVO.

When we disaggregated the effect of IVA by diagnosis, we found that with a modest change in CMT, IVA improved the BCVA significantly among patients with DMO. Many studies have previously reported the good effect of IVA in DMO for both CMT and BCVA [3, 13–15]. However, some of those studies followed up patients for a longer period (6months) [3, 9]. Improvement in vision is an important expectation among almost all patients with visual impairment that seek eye care services. In our setting, this strengthened our evidence of benefits of IVA for treatment of DMO: it is effective, cheap, available and affordable to our population compared to other approved VEGF drugs. In many resource limited settings in sub-Saharan Africa, using IVA could reduce the burden of visual impairment among DM patients presenting with MO, at least in the 3 months window that we studied. Although we did not collect data on guality of life, we have reason to believe that improvement in vision could improve the quality of life of these patients. Our previous work among

Table 2.    CMT and BCVA at 3 months after IVA.								
Aetiologies	Baseline	SD	Month 3	SD	Difference	P value		
Overall								
CMT	426.9	135.9	311.2	134.8	115.7	0.0008		
BCVA	0.7	0.38	0.38	0.36	0.34	0.003		
Diabetic retinopathy								
CMT	402.41	121.56	325.64	152.86	76.76	0.1228		
BCVA	0.74	0.33	0.34	0.31	0.40	0.0019*		
Retinal vein occlusion								
CMT	406.50	175.56	244.63	38.98	161.88	0.0311*		
BCVA	0.75	0.49	0.39	0.46	0.36	0.2729		
Hypertensive retinopathy	Hypertensive retinopathy							
CMT	571.75	69.30	421.50	152.03	150.25	0.0962		
BCVA	0.93	0.43	0.40	0.32	0.53	0.1766		
Post-operative CMO								
CMT	426.67	66.12	259.67	82.07	167.00	0.1869		
BCVA	0.30	0.17	0.57	0.55	-0.27	0.5471		

P value generated using the student's t-test, CMT Central Macular Thickness in µm, BCVA Best Corrected Visual Acuity in LogMAR, CMO cystoid macular oedema.

Table 3.	Predictors of a change ir	CMT at 3 months after Intravitreal	Avastin Injection, $n = 32$ .
----------	---------------------------	------------------------------------	-------------------------------

Variable	Univariate analysis			Multivariate analysis			
	Coefficient	(95% CI)	p-value	adjusted Coefficient	(95% CI)	p-value	
Age*	1.01	(-4.51-6.53)	0.712				
Sex (being female)*	9.37	(—119–138)	0.883				
Alcohol intake	87.1	(-87.1-261)	0.315				
History of smoking	-19.4	(-146-107)	0.757				
Diabetes	-62.4	(-193-68.5)	0.338				
Hypertension*	135	(12.8–259)	0.032				
Previous eye surgery	-31.3	(-174-111)	0.658				
BMI (for every increase in one unit)	-1.09	(-12.1-14.3)	0.868				
RBS (for every increase in one unit)	-11.4	(-28.7-5.83)	0.186				
Exudates*	-161	(-420-98)	0.0214				
Haemorrhage	81.7	(-43.5-207)	0.193				
Cotton wool spot*	-149	(-26.7-30.3)	0.016				
Pattern of Macular Oedema							
Cystoid	1		0.322				
Diffuse	-62.4	(					
Diagnosis*							
Other causes	1		0.635				
DMO	-73.5	(-277-130)					
Post cataract	16.75	263–297)					
Retinal Vascular Occlusion	11.6	(-212-236)					
Baseline CMT (for every increase in 1)*	0.84	(0.48–1.21)	<0.001	0.86	(0.48–1.24)	<0.001	
Baseline BCVA (for every increase in 0.1 logMAR)	58.6	(-63-210)	0.478				

BCVA best corrected visual acuity, BMI Body Mass Index, CMT central macular thickness, LogMAR logarithm of maximum angle of resolution, RBS Random Blood Sugar. \*Factors with crude p value of less than 0.1. In the model, all factors were adjusted for age, sex and baseline CMT.

Variable	Univariate analysis			Multivariate analysis		
	Coefficient	(95% CI)	p-value	adjusted Coefficient	(95% CI)	<i>p</i> -value
Age*	-0.01	(-0.03-0.12)	0.451			
Sex (being female)*	0.01	(-0.44-0.45)	0.976			
Alcohol intake*	0.65	(0.75–1.21)	0.028			
History of smoking*	0.67	(0.30–1.03)	0.001	0.37	(0.14–0.60)	<0.003
Diabetes	0.82	(-0.38-0.54)	0.718			
Hypertension	0.02	(-0.45-0.49)	0.945			
Previous eye surgery	-0.11	(-0.60-0.39)	0.665			
BMI (for every increase in one unit)	0.02	(-0.02-0.68)	0.321			
RBS (for every increase in one unit)	-0.01	(-0.07-0.05)	0.722			
Exudates	0.05	(-0.88-0.97)	0.920			
Haemorrhage	-0.01	(-0.46-0.44)	0.976			
Cotton wool spot	0.05	(-0.40-0.50)	0.821			
Pattern of Macular Oedema						
Cystoid	1		0.647			
Diffuse	0.10	(-0.35-0.55)				
Diagnosis						
Other causes	1		0.332			
DMO	0.13	(-0.82-0.56)				
Post cataract	-0.79	(-1.73-0.16)				
Retinal Vascular Occlusion	-0.16	(-0.92-0.59)				
Baseline CMT (for every increase in 1)	-0.001	(-0.002-0.002)	0.784			
Baseline BCVA (for every increase in 0.1 logMAR)*	1.30	(0.97–1.63)	<0.001	1.18	(0.86–1.50)	<0.001

**Table 4.** Predictors of a change in BCVA at 3 months after Intravitreal Avastin Injection, n = 32.

BCVA best corrected visual acuity, BMI Body Mass Index, CMT central macular thickness, LogMAR logarithm of maximum angle of resolution, RBS Random Blood Sugar. \*Factors with crude p value of less than 0.1. In the model, all factors were adjusted for age, sex and baseline vision.

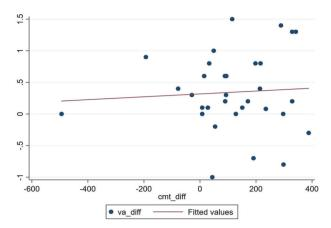

**Fig. 3** Change in best corrected visual acuity versus change in central macular thickness. Y-axis shows change in BCVA and X-axis shows change in CMT.

patients with keratitis showed that an improvement in vision was associated with improved quality of life [16].

Conversely, although there was a marked improvement in CMT in patients with ME due to RVO, this was not associated with a corresponding improvement in BCVA. Although both improvement in CMT and BCVA have been reported in other studies for RVO, this was not the case in our setting [6, 17]. Of note, our study had few numbers of patients with RVO (eight patients) and five of them had central retinal vein occlusion (CRVO) which usually has a poor visual prognosis.

We also analysed for baseline factors associated with an improvement in CMT or BCVA at 3 months. Our study found that having a high baseline CMT was associated with an improvement of CMT at three months after IVA injection. Patients who had a high baseline CMT could more likely achieve great improvement at three months of the treatment. Few studies that investigated predictors of changes in CMT at three months post IVA therapy have reported age (<60 years), a low baseline CMT, presence of sub foveal fluid, OCT pattern of MO, and glycaemic control as significant factors of change in CMT [6, 13, 18]. However, the factors influencing the change in CMT after IVA treatment for MO remain variable. There could be some other unknown individual-related factors such as genetic, life style, race, environment which need to be identified through a large scale study.

Our study found that baseline BCVA was the strongest predictor of visual improvement at three months after IVA treatment. Patients who had severe visual impairement at baseline were more likely to have a marked improvement in vision at three months. Other studies have reported duration of MO before the treatment, OCT pattern of MO and glycaemic control as predictors of improvement in vision. Previous laser treatment was reported as a negative predictor of visual improvement [17, 18].

#### Strengths and limitations of the study

DR is a rising problem in sub-Saharan Africa, the positive findings of the effect of IVA in improving vision among patients with DMO provide some evidence for advocacy for access to treatment in such resource limited settings. However, it was generally a smaller study with a shorter follow up period.

#### Conclusion

IVA resulted in significant visual and anatomical improvement in MO three months after treatment. Improvement in vision was most marked among patients with DMO, compared to other causes of MO. In patients with RVO, however, although there was an improvement in CMT, there was no corresponding improvement in vision. A high baseline CMT was a strong predictor of CMT improvement whereas a

# Recommendations

Based on these preliminary findings, a larger scale study of the effectiveness and cost-effectiveness of Avastin for diabetic MO in Uganda is warranted to optimise patient selection.

# REFERENCES

- 1. Jack J Kanski BB. Kanski's Clinical Ophthalmology, A Systematic Approach. 8 ed. Australia: Elsevier Saunders Ltd.; 2016.
- Ollendorf DA, Colby JA, Pearson SD. Comparative effectiveness of anti-VEGF agents for diabetic macular edema. Int J Technol Assess Health Care. 2013;29:392–401.
- Tareen I-U-H, Rahman A, Mahar PS, Memon MS. Primary effects of intravitreal bevacizumab in patients with diabetic macular edema. Pak J Med Sci. 2013;29:1018–22.
- Lee R, Wong TY, Sabanayagam C. Epidemiology of diabetic retinopathy, diabetic macular edema and related vision loss. Eye Vis. 2015;2:17.
- Genentech. Avastin 
  <sup>®</sup> (Bevacizumab), Full prescribing informations for medical professionals. https://www.gene.com 2011. (Accessed 12 Oct 2018).
- Wang M-Z, Feng K, Lu Y, Qian F, Lu XR, Zang SW, et al. Predictors of short-term outcomes related to central subfield foveal thickness after intravitreal bevacizumab for macular edema due to central retinal vein occlusion. Int J Ophthalmol. 2016;9:86–92.
- Network DRCR. Aflibercept, bevacizumab, or ranibizumab for diabetic macular edema. N. Engl J Med. 2015;372:1193–203. 2015/03/26
- Organization WH. Change the definition of blindness. Disponível no endereço eletrônico http://www.who.int/blindness/ChangetheDefinitionofBlindness.pdf.2008.
- Arevalo JF, Sanchez JG, Fromow-Guerra J, Wu L, Berrocal MH, Farah ME, et al. Comparison of two doses of primary intravitreal bevacizumab (Avastin) for diffuse diabetic macular edema: results from the Pan-American Collaborative Retina Study Group (PACORES) at 12-month follow-up. Graefes Arch Clin Exp Ophthalmol. 2009;247:735–43.
- 10. Johnson MW. Etiology and treatment of macular edema. Am J Ophthalmol. 2009;147:11–21. e11
- Catier A, Tadayoni R, Paques M, Erginay A, Haouchine B, Gaudric A, et al. Characterization of macular edema from various etiologies by optical coherence tomography. Am J Ophthalmol. 2005;140:200–6.
- Federation ID. International Diabetes Federation, IDF World Atlas, "The Global burden" IDF 2019; 9: https://www.google.com/search?q=Federation+ID. +International+Diabetes+Federation%2C+IDF+World+Atlas%2C+%22The+ Global+burden%22+IDF+2019%3B+9&oq=Federation+ID.+International +Diabetes+Federation%2C+IDF+World+Atlas%2C+%22The+Global+burden %22+IDF+2019%3B+9&aqs=chrome.69i57.4714j0j7&sourceid=chrome&ie= UTF-8 (accessed 06 Dec 2020).
- Bafaraj AN, Alshammari HS, Alshammari FS, Alibrahim AK, Masaud JS. Visual and anatomical outcomes after single injection of intravitreal bevacizumab (Avastin) in patients with diabetic macular edema. Ann Int Med Den Res. 2017;3:07–10. 2017
- Cai S, Bressler NM. Aflibercept, bevacizumab or ranibizumab for diabetic macular oedema: recent clinically relevant findings from DRCR.net Protocol T. Curr Opin Ophthalmol. 2017;28:636–43.
- Vyas S, Thapa R, Bajimaya S, Pradhan E, Paudyal G. Anatomical and visual outcome of intravitreal bevacizumab (Avastin) in patients with diabetic macular edema. Nepal J Ophthalmol. 2016;8:54–61.
- Arunga S, Wiafe G, Habtamu E, Onyango J, Gichuhi S, Leck A, et al. The impact of microbial keratitis on quality of life in Uganda. BMJ Open Ophthalmol. 2019;4:000351.
- Hirose M, Matsumiya W, Honda S, Nakamura M. Efficacy and visual prognostic factors of intravitreal bevacizumab as needed for macular edema secondary to central retinal vein occlusion. Clin Ophthalmol. 2014;8:2301–5.
- Kim TK, Shin HY, Kim SY, Lee YC, Lee MY. Factors influencing intravitreal bevacizumab and triamcinolone treatment in patients with diabetic macular edema. Eur J Ophthalmol. 2017;27:746–50.

# ACKNOWLEDGEMENTS

The authors would like to appreciate Mr Johnson Muiruri, Mr Bernard Nampa, Mr Grace Kansime and Ms Juliana Katushabe for helping in data collection.

# **AUTHOR CONTRIBUTIONS**

RRK was responsible for designing and writing the study protocol, screening eligible participants, conducting the study intervention and follow up of participants, entering and analyzing data, interpreting results, updating reference lists and writing the final report of the study. JO contributed to designing and writing of the protocol, to interpreting result and updating the final report. SR contributed to the designing of the study protocol, was responsible for supervising the screening process of eligible participants, supervising the procedure of intravitreal avastin injection and participant's follow ups, contributed to the final report writing. SA participated in designing and writing the final report and provided feedback on the report.

# FUNDING

RK was sponsored by a research grant from the Movimento Apostoico Cieccho (MAC) through the medical department of the Catholic Diocese of Bukavu (BDOM), in South-Kivu Province of the Democratic Republic of Congo (DRC). The funding organisation was not involved in the design, collection, analysis and review of this manuscript. The publication costs for this article were funded by The Queen Elizabeth Diamond Jubilee Trust through the Commonwealth Eye Health Consortium. The funding body did not participate in the design of the study, data collection and analysis, interpretation of data and writing the manuscript.

# **COMPETING INTERESTS**

The authors declare no competing interests.

# **ADDITIONAL INFORMATION**

Correspondence and requests for materials should be addressed to Rachel R. Kabunga.

Reprints and permission information is available at http://www.nature.com/ reprints

**Publisher's note** Springer Nature remains neutral with regard to jurisdictional claims in published maps and institutional affiliations.

**Open Access** This article is licensed under a Creative Commons Attribution-NonCommercial-NoDerivatives 4.0 International License, which permits any non-commercial use, sharing, distribution and reproduction in any medium or format, as long as you give appropriate credit to the original author(s) and the source, and provide a link to the Creative Commons license. You do not have permission under this license to share adapted material derived from this article or parts of it. The images or other third party material in this article are included in the article's Creative Commons license, unless indicated otherwise in a credit line to the material. If material is not included in the article's Creative Commons license and your intended use is not permitted by statutory regulation or exceeds the permitted use, you will need to obtain permission directly from the copyright holder. To view a copy of this license, visit http://creativecommons.org/licenses/by-nc-nd/4.0/.

© The Author(s) 2022, corrected publication 2022

50